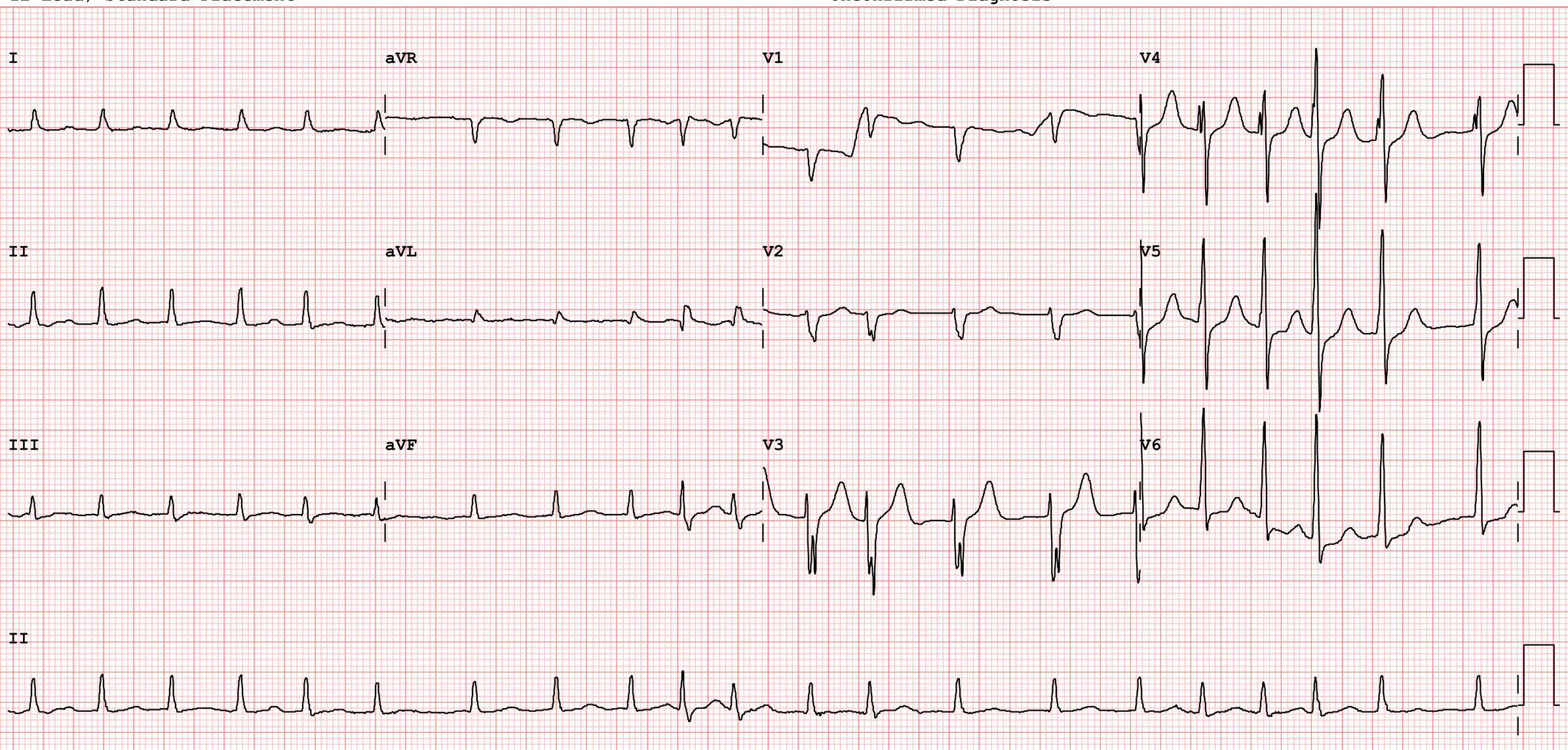
PINNITI VENKATAMMA 05/01/2024 12:52:36

77 Years Female SRINIVASA HEART CENTRE,HNK,WGL.

Rate	123	. ATRIAL FIBRILLATION	? atrial activity
RR	488	. PAIRED VENTRICULAR PREMATURE COMPLEXES	sequence of 2 V complexes
PR		. LOW VOLTAGE, EXTREMITY LEADS	all extremity leads <0.5mV
QRSD	102	. BORDERLINE PROLONGED QT INTERVAL	QTc >485mS
QT	347	. BASELINE WANDER IN LEAD(S) V1	
QTcB	497		
QTcF	441		
--AXIS--			
P			
QRS	45		
T	45		

- ABNORMAL ECG -

12 Lead; Standard Placement Unconfirmed Diagnosis



Device: Speed: 25 mm/sec Limb: 10 mm/mV Chest: 10.0 mm/mV F 60~ 0.15-150 Hz 100B CL P?